

**INTERIM REPORT: MORPHOLOGY PROGRAM**

**CASE STUDY MP5-05a**

**DIAGNOSIS: Haemolytic Anaemia**

Illustrated below are photographs taken from Slide MP5-05a to demonstrate the morphological features in case study 1.



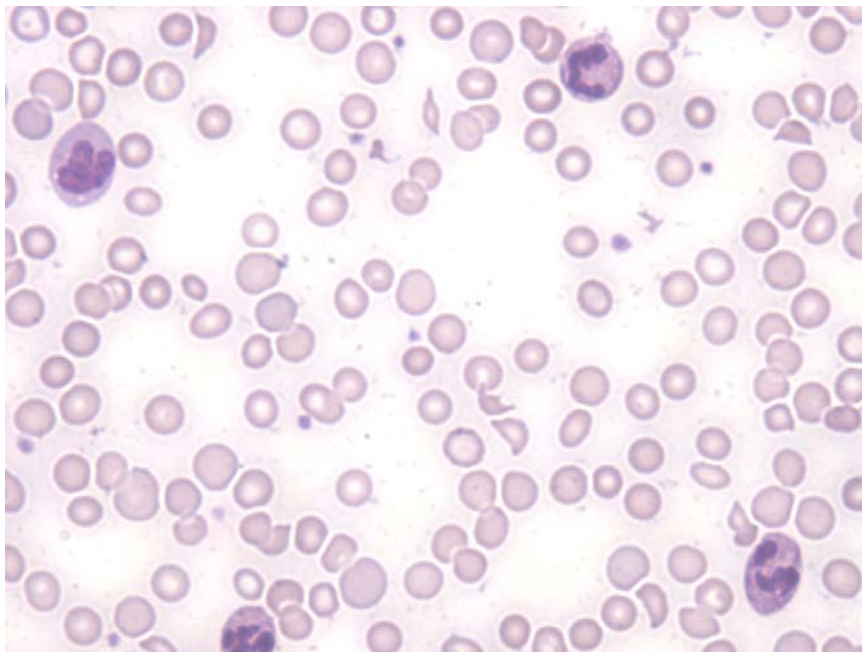

Discussion and other diagnostic interpretations that have been considered acceptable, by the Morphology Committee, will be listed in your final report.