**INTERIM REPORT: MORPHOLOGY PROGRAM
CASE STUDY MP7-10a DIAGNOSIS:**

May-Hegglin Anomaly

Illustrated below are photographs taken from Slide MP7-10a to demonstrate the morphological features in case study 1.



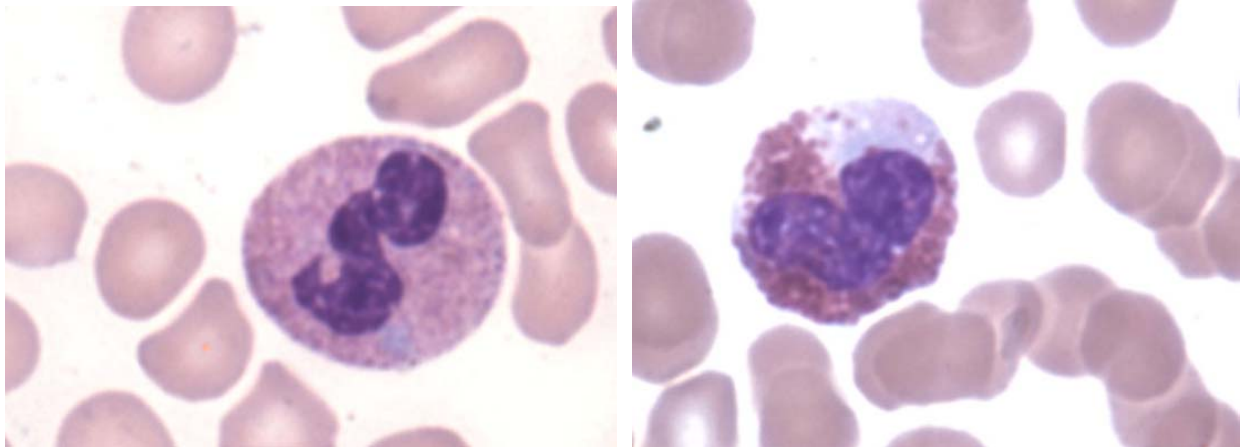

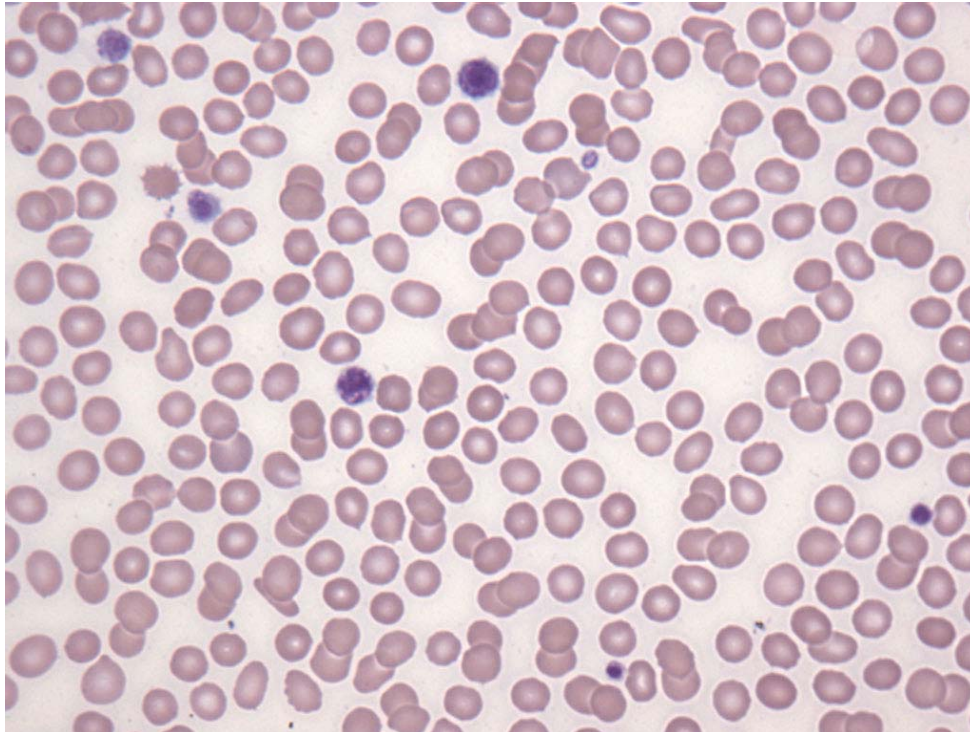

Discussion and other diagnostic interpretations that have been considered acceptable, by the Morphology Committee, will be listed in your final report.