**INTERIM REPORT: MORPHOLOGY PROGRAM
CASE STUDY MO8-02b DIAGNOSIS:**

Acute Myelomonocytic Leukaemia

Illustrated below are photographs taken from Slide MO8-02b to demonstrate the morphological features in case study 2.



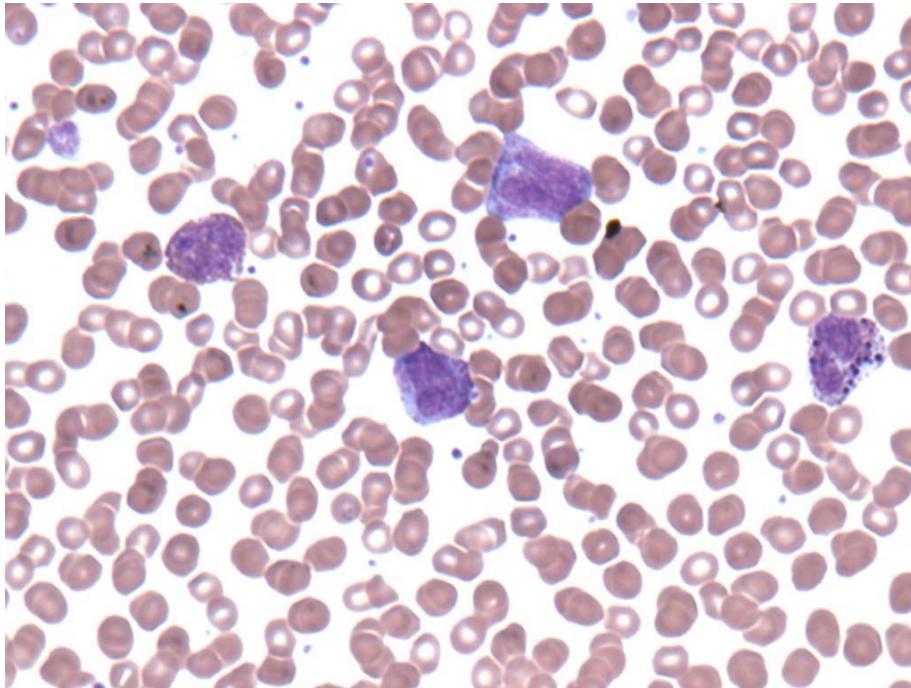

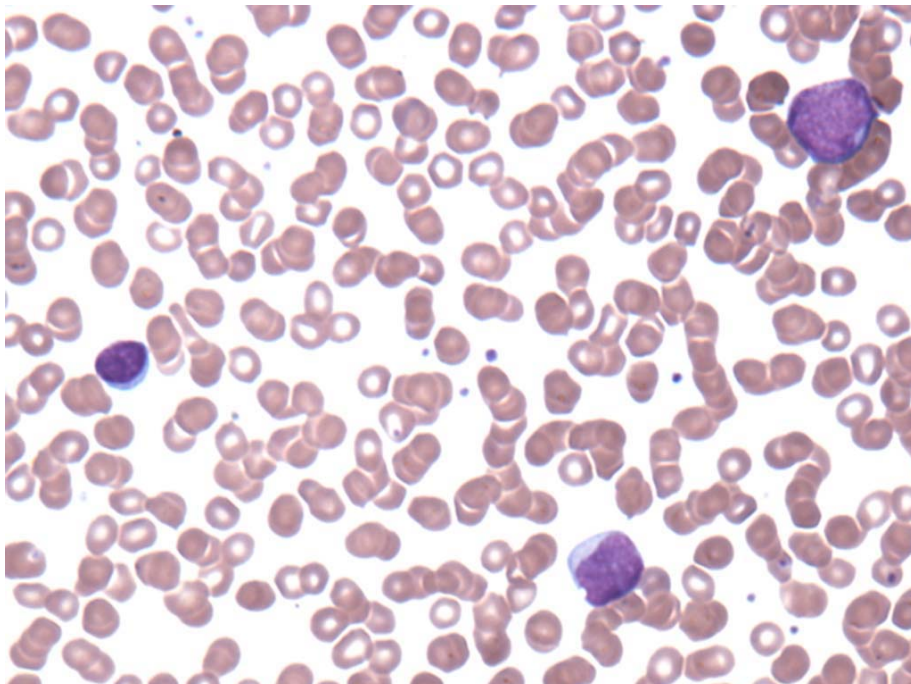

Discussion and other diagnostic interpretations that have been considered acceptable, by the Morphology Committee, will be listed in your final report.