**INTERIM REPORT: MORPHOLOGY PROGRAM
CASE STUDY MO8-07a DIAGNOSIS:**

Congenital Pelger Huet anomaly

Illustrated below are photographs taken from Slide MO8-07a to demonstrate the morphological features in case study 1.



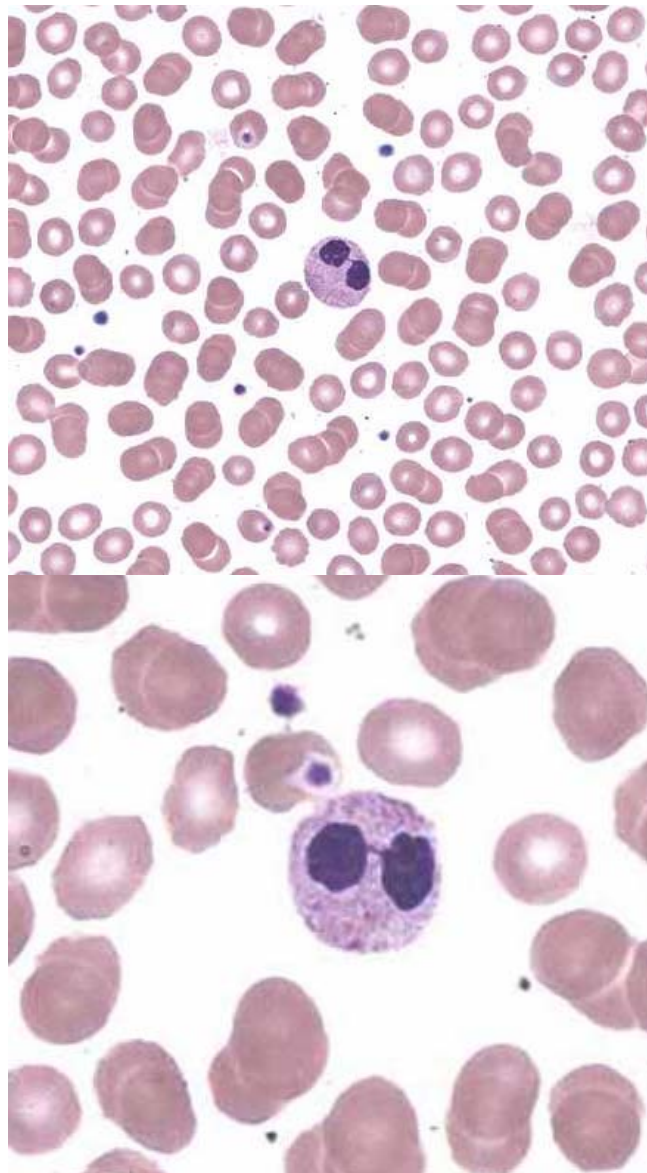

Discussion and other diagnostic interpretations that have been considered acceptable, by the Morphology Committee, will be listed in your final report.