**INTERIM REPORT: MORPHOLOGY PROGRAM
CASE STUDY MO9-10a DIAGNOSIS:
Pyruvate kinase deficiency – Splenectomy/Hyposplenism**

Illustrated below are photographs taken from Slide MO9-10a to demonstrate the morphological features in case study 1



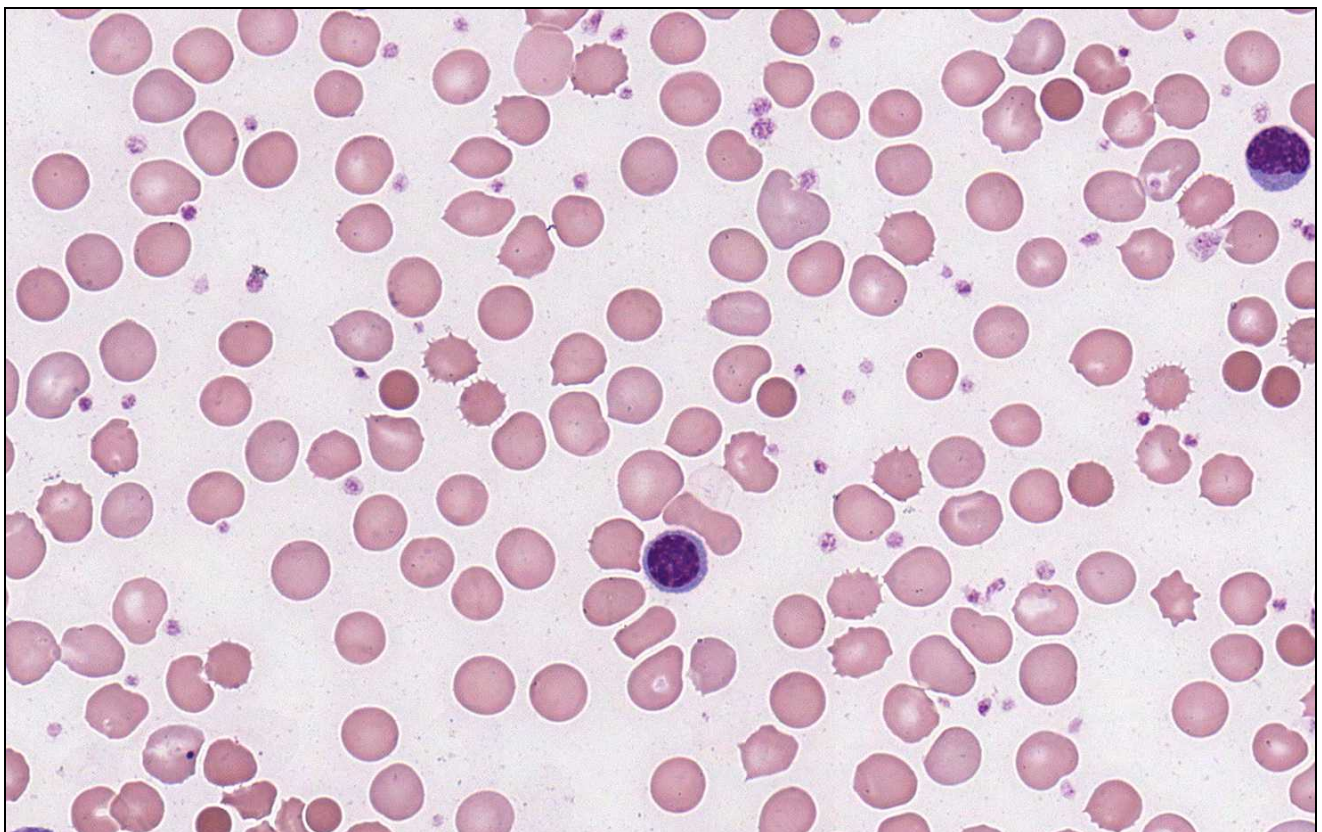

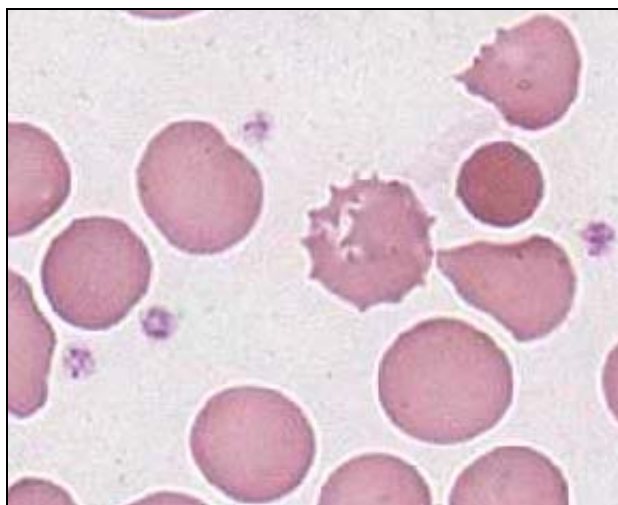

Discussion and other diagnostic interpretations that have been considered acceptable, by the Morphology Committee, will be listed in your final report.