**INTERIM REPORT: MORPHOLOGY PROGRAM
CASE STUDY MO10-02a DIAGNOSIS:
Iron deficiency anaemia**

Illustrated below are photographs taken from Slide MO10-02a to demonstrate the morphological features in case study 1



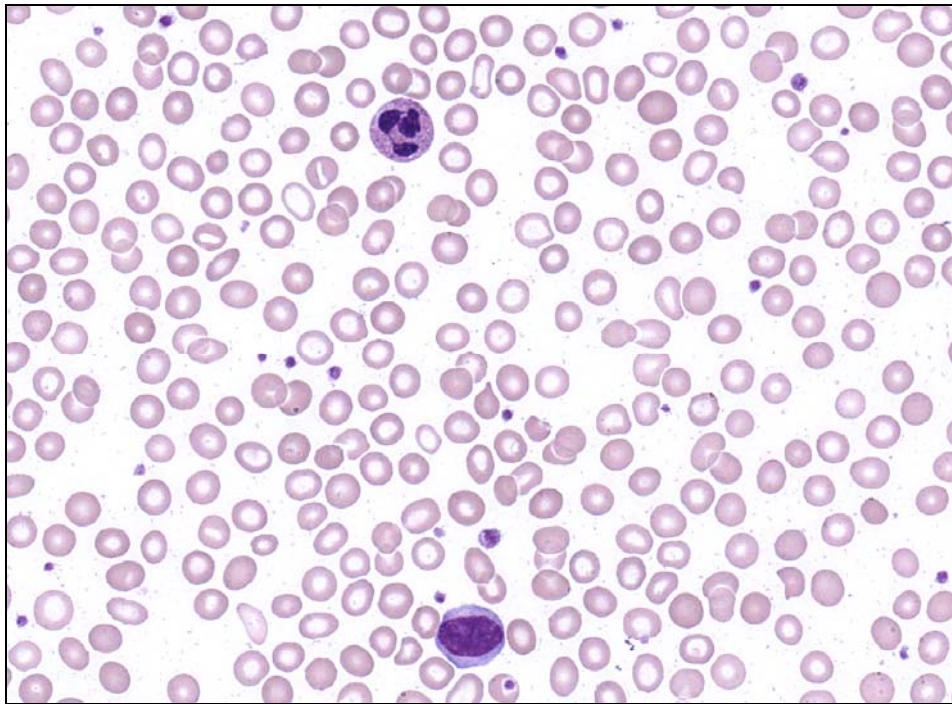

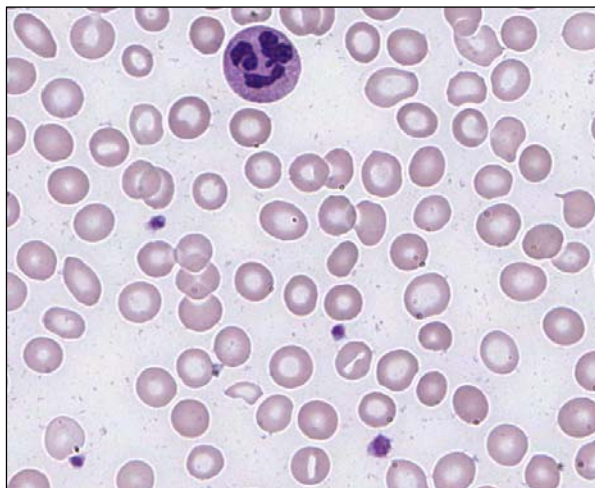

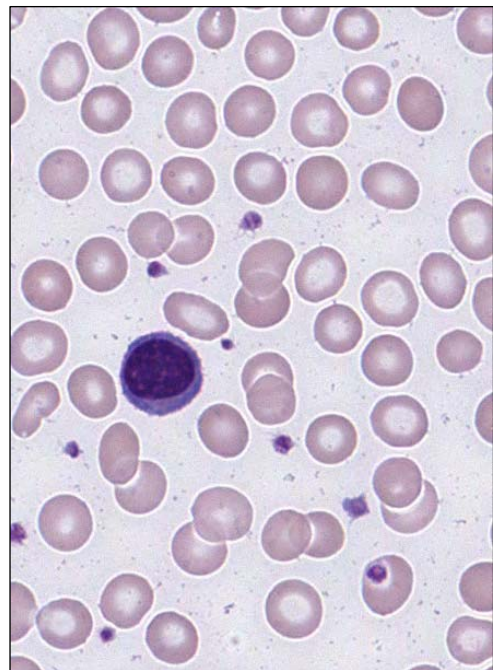

Discussion and other diagnostic interpretations that have been considered acceptable, by the Morphology Committee, will be listed in your final report.