

INTERIM REPORT: MALARIAL PARASITE PROGRAM

CASE STUDY MA8-03a/b DIAGNOSIS:

Plasmodium Vivax

Illustrated below are photographs taken from Slide MA8-03a/b to demonstrate the morphological features in case study 1



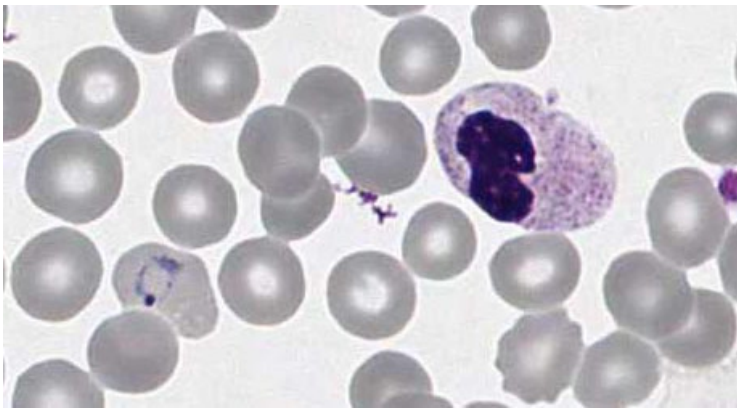

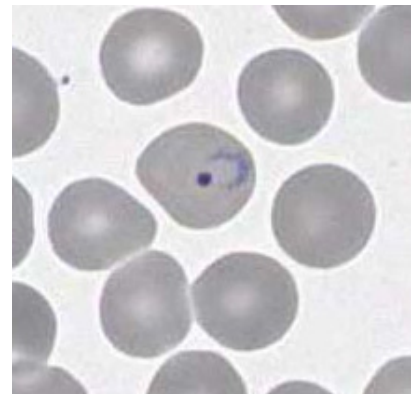

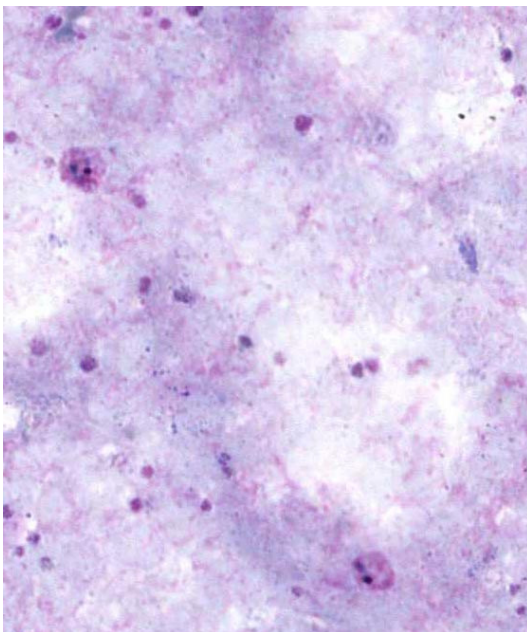

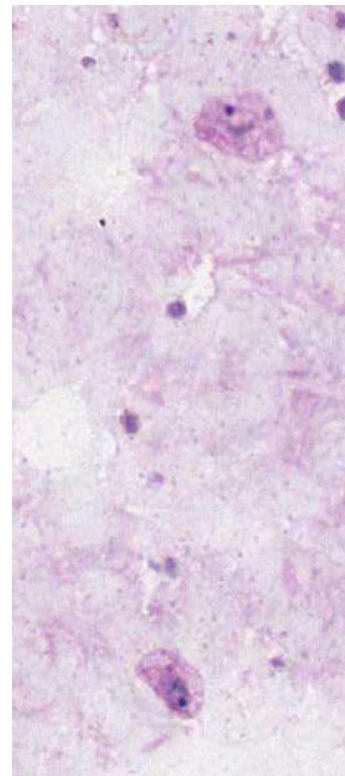

Discussion and other diagnostic interpretations that have been considered acceptable, by the Malarial Parasite Committee, will be listed in your final report.